Epitelios

Epitelios formados por una capa de células



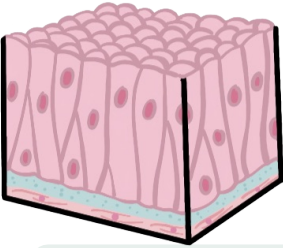

Pseudo-estratificado



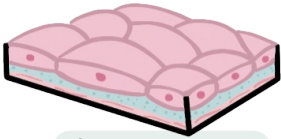

Simple escamoso



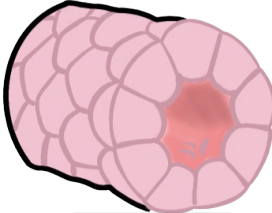

Simple cúbico

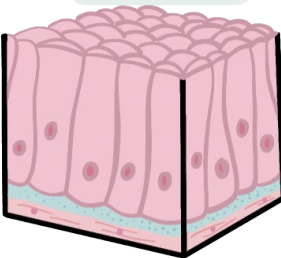

Simple prismático

Fosas nasales, tráquea y bronquios

Alveolos, revestimiento de vasos sanguíneos y linfáticos

Piel, boca, esófago



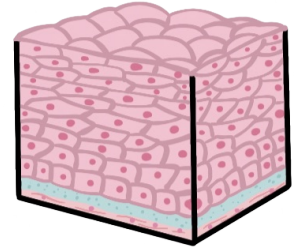

Estratificado escamoso



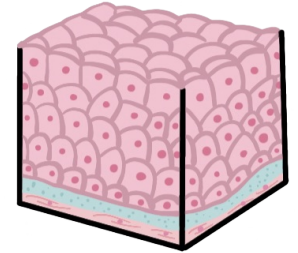

Estratificado de transición



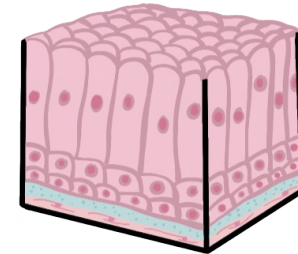

Estratificado prismático

Vejiga

Túbulos renales

Estómago

Uretra

